Ulcerative colitis in husband and wife. First report in Mexico

Méndez-Sánchez N, Pichardo-Bahena R, Uribe Esquivel M.

Departments of Biomedical Research and Gastroenterology and Pathology. Medica Sur Clinic & Foundation, Mexico, DF. Mexico.

Correspondence author: Nahum Méndez-Sánchez, M.D., PhD. Departments of Biomedical Research and Gastroenterology. Medica Sur Clinic & Foundation, Puente de Piedra 150, Col. Toriello Guerra, Tlalpan, 14050 Mexico City, Mexico. Phone: (+525) 55606-6222 ext. 4215; Fax: (+525) 55666-4031; *E-mail*: nmendez@medicasur.org.mx

Received: January 17th, 2008 • Accepted on: June 25th, 2009

Abstract

The prevalence of inflammatory bowel disease in Mexico is low. The occurrence in familial cases has been attributed to genetic influences. We described the first report of inflammatory bowel diseases in one pairs of husband-wife in Mexico. According with characteristics of this case, we can speculate that the environmental and infectious etiology might play some role in the development of IBD.

Key words: inflammatory bowel disease, ulcerative colitis, Crohn's disease, Mexico

Resumen

La prevalencia de enfermedad inflamatoria intestinal (EII) en México es baja. Mientras que su presencia intrafamiliar se ha atribuido a influencias genéticas. En el presente manuscrito describimos el primer caso de enfermedad inflamatoria intestinal en una pareja de esposos en México. De acuerdo con las características del caso, podemos especular que la etiología ambiental e infecciosa podría jugar algún papel en el desarrollo de la EII.

Palabras clave: enfermedad inflamatoria intestinal, colitis ulcerativa, enfermedad de Crohn, México.

Introduction

The prevalence of inflammatory bowel disease (IBD) in Mexico is unknown. However, on the bases of studies carried-out in hospitalized patients, it has been suggested that it is low.¹ On the other hand, the occurrence of familial cases has been ascribed to genetic influences (HLA-DR1 is associated with genetic susceptibility to IBD in the Mexican mestizo population [p = 0.003, OR= 3.9]),² environmental factors, or a combination of both. So far the rarity of IBD in married couples has been considered against the importance of

environmental factors.^{3,4} In the north of Europe and United States varies from four to eight cases per 100,000 people/year.⁵⁻⁷ It has been reported several cases of IBD in married couples.^{8,9}

Case report

The patient, a 26-year-old woman, she was born in Mexico City without family history of IBD. She was referred to the hospital with a five months history of diarrhea with blood and blood watery stools. A colonoscopy and biopsy (**Figure 1**) confirmed ulcerative colitis (UC). Her symptoms were controlled after treatment. At the time of the diagnosis her marital

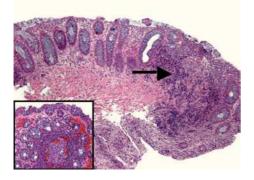

Figure 1.

Biopsy of rectum has altered architectural pattern and lymphoplasmocitary infiltration (arrow). In other areas are nodular lymphoid hyperplasias with germinal center (inset), diminution of mucous production and Paneth cells metaplasia (arrow head)

status was single and she got married two years later. Currently she is under medical treatment for UC and she did not develop any complications related with UC. Her husband a 29 years old man born in Mexico City as well as his parents, but their grand parents came to Mexico from Spain. He was well for three years after he get married when he presented abdominal symptoms and the diagnosis of duodenal ulcer, tubulovillous colonic polyps, hepatic steatosis and hypercholesterolemia were made. One year later he developed diarrhea with blood. A colonoscopy and biopsy confirmed UC and no polyps (Figure 2). At the present time he is under treatment for UC and also for gastroesophageal reflux disease. He did not develop any complications related with UC.

Discussion

Epidemiological studies of IBD in Northern France and Belgium have shown a higher incidence of Crohn's disease (CD) than UC and the presence of many familial clusterings, some of which are extraordinary.¹⁰ In 1994 Comes et al.⁹ reported 10 instances conjugal IBD in Europe and the same group of researches reported the results of study carried-out in the same area. They registered thirty conjugal instances. Seventeen were concordant for CD and 3 for UC. In addition they found that most couples got the disease after cohabitation. According with their results they suggested an etiologic role for environmental factors.

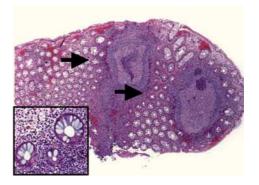

Figure 2. In the biopsy of rectum are lymphoplasmocitary infiltrations diffuse and nodular with germinal centers (arrows) with distortion architectural pattern. In the crypts are diminutions in the mucous production (inset)

The present case is the first Mexican report of a couple with IBD. According with characteristics of this case, we can speculate that the environmental and infectious etiology might play some role in the development of IBD.

Whether this factor is related to the increased intestinal permeability observed in spouses of patients with CD is unknown. Firstly, as we mention above the prevalence of IBD in Mexico is low. Secondly, husband and wife **were not consan**guineous and both of them are mestizo. Thirdly, they have not family history of IBD and, fourth they were not smokers.

The clinical spectrum of IBD in this couple shown that the spouse presented the disease before cohabitation. The time period among the experienced first symptoms and the diagnosis between spouse and husband was four years. In the study by Söderholm et al.,¹¹ all spouses with an increased baseline permeability had lived with their CD partner for more than 10 years; suggesting barrier dysfunction as an early event in mucosal inflammation.

Some studies have shown an increase in intestinal permeability in response to acetylsalicylic acid in 30%-40% of CD relatives, suggesting a hereditary disturbance of the mucosal defense system. Acetylsalicylic acid has been found to increase tight juction permeability via an effect on mitochondrial oxidative phosphorylation.^{12,13} They were concordant for UC compared with other series where CD was the most frequent diagnosis.4,8,9

Finally, it has been suggested that infectious gastroenteritis (IGE) is responsible to the development of several secondary or chronic health conditions, such as IBD. In fact, Porter et al.¹⁴ in an elegant study found that IGE increased the risk of IBD (odds ratio, 1.40; 95% confidence interval, 1.19 –1.66). The risk was slightly higher for Crohn's disease compared with ulcerative colitis.

Considering the present data of this Mexican couple with IBD, we can conclude that IBD is heterogeneous disorder of mutifactorial etiology in which hereditary (genetic) and environmental (microbial, behaviour) factors interact to produce the disease. However, more studies are necessary to understand the relation between microflora and the immune system in healthy and UC patients.

References

- Perez-Torres E, Sobrino-Cossio S, Garcia-Guerrero VA, Murguia-Dominguez 1. D, Bernal-Sahagun F. Crohn disease. Medico-surgical experience. A 10 year retrospective study. Rev Gastroenterol Mex 1992;57:21-26.
- 2. Yamamoto-Furusho JK, Uscanga LF, Vargas-Alarcon G, cols. Clinical and genetic heterogeneity in Mexican patients with ulcerative colitis. Hum Immunol 2003;64:119-123
- 3. Peña AS. Genetics of inflammatory bowel diseases--past, present, and future. Dig Dis 2003;21:85-90
- Lewkonia RMMcConnell RB. Progress report. familial inflammatory bowel disease--heredity or environment? Gut 1976; 17: 235-241. 4 5.
- Loftus EV, Silverstein MD, Sandborn WJ, Tremaine WJ, Harmsen WS, Zinsmeister AR. Crohn's disease in Olmsted Country, Minnesota, 1940-1993: incidence, prevalence, and survival. Gastroenterology 1998;114:1161-68.
- Trallori G, Palli D, Saieva C, et al . A population-based study of inflamma-tory bowel disease in Florence over 15 years (1978-92). Scand J Gastroenterol 6. 1996:31:892-899
- Barbieri D. Inflammatory bowel diseases. J Pediatr 2000;76:173-180. 8 Bennett RA, Rubin PHPresent DH. Frequency of inflammatory bowel disease
- in offspring of couples both presenting with inflammatory bowel disease. Gastroenterology 1991;100:1638-43. Comes MC, Gower-Rousseau C, Colombel JF, Belaiche J, Van-Kruiningen HJ,
- Nuttens MCCortot A. Inflammatory bowel disease in married couples: 10 cases in Nord Pas de Calais region of France and Liege county of Belgium. Gut 1994;35:1316-18
- Laharie D, Debeugny S, Peeters M, et al. Inflammatory bowel disease in 10.
- spouses and their offspring. Gastroenterology 2001;120:816-819. Soderholm JD, Olaison G, Peterson KH, et al. Augmented increase in tight juction permeability by luminal stimuli in the non-inflamed ileum of Crohn's 11 disease, Gut 2002:50:307-313.
- Söderholm JD, Wiren M, Franzen L. "Topical" phase effects of acetylsali-12. cylic acid on human small bowel epithelium: inhibition of oxidative phosphorylation and increased tight juction permeability. Gastroenterology 2000;118:A811.
- Somasundaram S, Rafi S, Hayllar J, et al. Mitochondrial damage: a possible 13. mechanism of the "topical phase of NSAID induced injury to the rat intes-tine. Gut 1997:41:344-353.
- 14. Porter CK, Tribble DR, Aliaga PA, Halvorson HA, Riddle MS. Infectious gastroenteritis and risk of developing inflammatory bowel disease. Gastroenterology 2008;135:781-6.