



SCIENTIFIC LETTER

Incidental transhepatic placement of a percutaneous endoscopic gastrostomy tube. Presentation of a rare complication and a literature review[☆]



Colocación incidental transhepática de una sonda de gastrostomía endoscópica percutánea. Presentación de una complicación poco frecuente y revisión de la literatura

We present herein the case of a 17-year-old female diagnosed with stage IV extranodal natural killer (NK)/T-cell lymphoma, nasal type, with extensive craniofacial involvement documented by computed axial tomography (CAT). After receiving the first chemotherapy regimen, she developed multiple organ failure and had a prolonged hospital stay. Due to the presence of odynophagia and intolerance to oral intake, the placement of a percutaneous endoscopic gastrostomy for feeding was ordered.

The procedure was performed with the patient under sedation in the dorsal decubitus position. During the endoscopy, an infiltrative lesion was observed on the paladar that communicated with the nasopharynx. No other alteration was observed in the rest of the study. After adequate endoscopic transillumination and digital pressure, the puncture site in the abdominal wall was located. During the procedure, the patient presented with dyspnea and so her position was modified, inclining the bed to 80°, and the procedure was completed, utilizing the pull-through technique, with no immediate complications.

Eight hours after the procedure, nutrition was administered, with no flow or leak complications. Upon examination, the patient presented with intense abdominal pain, with no systemic inflammatory response or signs of peritoneal irritation. Laboratory test results showed no decrease in hemoglobin or leukocytosis, only the already known thrombocytopenia (88,000 platelets). Due to symptom persistence, an abdominal CAT scan was ordered, showing the tube passing through the liver (segment III) and



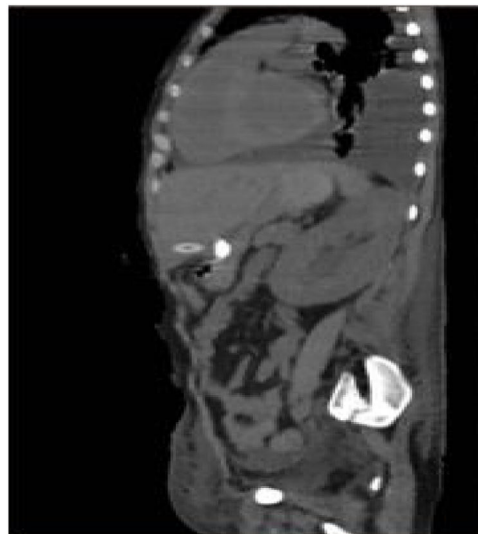

Figure 1 Sagittal view of the CAT scan, showing the passage of the tube through liver segment III.

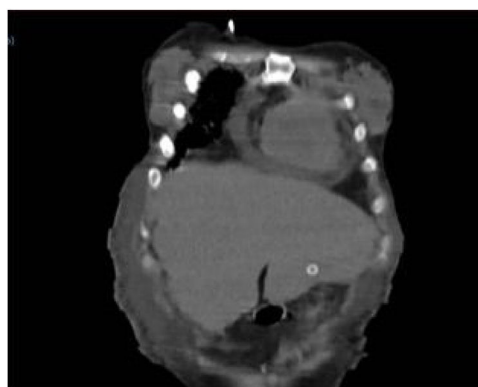

Figure 2 Coronal view of the CAT scan, also showing the passage of the tube through liver segment III.

the internal bumper in place within the stomach. There were no signs of bleeding or perforation (Figs. 1 and 2).

Because of the risk for bleeding and the prognosis of the underlying disease, the decision was made not to remove the tube. The patient remained stable and with no pain. One week later, an abdominal CAT scan, with contrast medium administered via the tube, showed no evidence of leaks, with adequate passage into the gastric chamber (Fig. 3).

Diet through the gastrostomy was begun. Tolerance was good and the patient was released to her home 3 days later with no complications.

[☆] Please cite this article as: Picazo-Ferrera K, Escobedo-Paredes DM, Herrera-Servín MA, Hernández-Guerrero AI, Ramírez-Solis ME. Colocación incidental transhepática de una sonda de gastrostomía endoscópica percutánea. Presentación de una complicación poco frecuente y revisión de la literatura. *Revista de Gastroenterología de México*. 2020;85:479–481.



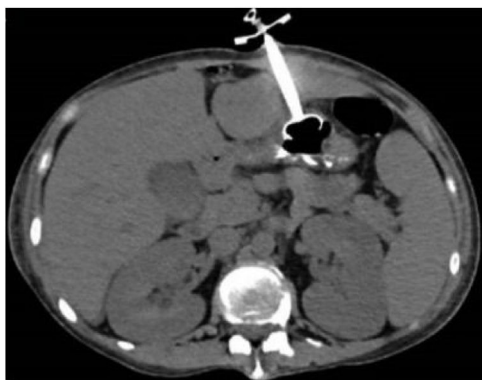

Figure 3 Axial view of the CAT scan, showing the intragastric internal bumper with no contrast medium leakage.

Percutaneous endoscopic gastrostomy is the method of choice for establishing long-term enteral access in patients with preserved intestinal function that are unable to have oral feeding. In 1980, Gauderer et al. described its efficacy as an alternative to placement by laparotomy.¹ Its technical success rate is currently above 95%. The most frequent indications are neurologic disorders, followed by tumors of the head and neck.² Contraindications are coagulopathy, marked ascites, abdominal wall infection, bowel obstruction, carcinomatosis, gastric varices, or the interposition of an organ.³

Around 250,000 endoscopic gastrostomy tubes are placed every year in the United States.⁴ A complication rate of 16% is reported, of which 81% are considered minor.⁵ Major complications are significant bleeding, necrotizing fasciitis, buried bumper syndrome, tumor seeding, and adjacent organ injury.⁶

Incidental injury to the liver is extremely rare. In 2018, Chhaparia et al. reported a total of 7 cases described up to that year.⁷

In all the cases reported, the traction method was performed and there were no immediate complications. Diagnosis was made after post-procedure day 4, with a range of 4–75 days, in 85% of the cases.^{8–11}

The pivotal datum in 42% of the cases was abdominal pain, 28% of patients were asymptomatic, 14% experienced tube dysfunction 60 days after placement, 14% presented with hypovolemic shock, and 14% had elevated transaminase levels, fever, and chills. Diagnosis was made through abdominal ultrasound in 42% of the cases, through CAT scanning in 42%, and through abdominal radiography, with contrast medium administration via the tube in 14%.^{8–11}

Management was determined by the clinical progression of the patient. In 2 of the 3 cases that manifested only with abdominal pain, management was conservative, with no need to remove the tube and no sequelae related to its transhepatic passage. Exploratory laparotomy was performed in the remaining case, with tube removal and the placement of a new tube one week later. The same management was implemented in the case that presented with tube dysfunction 2 and a half months after placement. The patients with systemic inflammatory response or bleeding required surgical management.^{8,10,12}

To the best of our knowledge, our patient is presently the eighth case reported in the literature. The elevation of the

headboard to 80° after the transillumination of the abdominal wall was a likely predisposing factor. In that position, the edge of the liver shifted underneath the costal ridge, possibly contributing to the transhepatic placement of the tube. Therefore, we recommend avoiding that position. If changing the position of the patient during the procedure is necessary, the puncture site should be newly verified through digital pressure and transillumination. Given the heterogeneity of the cases described, it is not possible to standardize a diagnostic or treatment algorithm. We propose conservative management, as long as the condition of the patient allows it. A PEG tube can even be used, when it remains functional. If the patient continues to present with symptoms or with signs of hemodynamic instability or sepsis, the tube should be removed, preferably through a surgical approach, to control injury to the hepatic parenchyma. Its replacement, if needed, can be carried out at a later date.

Ethical disclosures

Informed consent was requested of the patient to receive treatment or participate in the present study. This article contains no personal information allowing the patient to be identified.

The present article complies with the current bioethics research regulations.

Financial disclosure

No type of financial support was received.

Conflict of interest

None of the authors has a conflict of interest regarding the publication of the present article.

References

- Gauderer MW, Ponsky JL, Izant RJ. Gastrostomy without laparotomy: a percutaneous endoscopic technique. *J Pediatr Surg.* 1980;15:872–5.
- Itkin M, DeLegge MH, Fang JC, et al. Multidisciplinary Practical Guidelines for Gastrointestinal Access for Enteral Nutrition and Decompression From the Society of Interventional Radiology and American Gastroenterological Association (AGA) Institute, With Endorsement by Canadian Interventional Radiological Association (CIRA) and Cardiovascular and Interventional Radiological Society of Europe (CIRSE). *Gastroenterology.* 2011;141:742–65.
- Rahnemai-Azar AA, Rahnemaiazar AA, Naghshizadian R, et al. Percutaneous endoscopic gastrostomy: indications, technique, complications and management. *World J Gastroenterol.* 2014;20:7739–51.
- Gauderer MWL. Percutaneous endoscopic gastrostomy—20 years later: a historical perspective. *J Pediatr Surg.* 2001;36:217–9.
- Taylor CA, Larson DE, Ballard DJ, et al. Predictors of outcome after percutaneous endoscopic gastrostomy: a community-based study. *Mayo Clin Proc.* 1992;67:1042–9.
- Hucl T, Spicak J. Complications of percutaneous endoscopic gastrostomy. *Best Pract Res Clin Gastroenterol.* 2016;30:769–81.
- Chhaparia A, Hammami MB, Bassuner J, et al. Trans-hepatic percutaneous endoscopic gastrostomy tube placement: a case

- report of a rare complication and literature review. *Gastroenterol Res.* 2018;11:145–9.
8. Chaer RA, Rekkas D, Trevino J, et al. Intra-hepatic placement of a PEG tube. *Gastrointest Endosc.* 2003;57:763–5.
 9. Gubler C, Wildi SM, Bauerfeind P. Liver injury during PEG tube placement: report of two cases. *Gastrointest Endosc.* 2005;61:346–8.
 10. Burke DT, Geller AI. Peritonitis secondary to the migration of a trans-hepatically-placed percutaneous endoscopic gastrostomy tube: a case report. *Arch Phys Med Rehabil.* 2009;90:354–7.
 11. Herta T, Hecker M, van Boemmel F, et al. Sonographic diagnosis of transhepatic placement of a percutaneous endoscopic gastrostomy (PEG) tube. *Endoscopy.* 2015;47 Suppl. 1:E453–454.
 12. Wiggins TF, Kaplan R, DeLegge MH. Acute hemorrhage following transhepatic PEG tube placement. *Dig Dis Sci.* 2007;52:167–9.

K. Picazo-Ferrera*, D.M. Escobedo-Paredes, M.A. Herrera-Servín, A.I. Hernández-Guerrero, M.E. Ramírez-Solis

Departamento de Endoscopia Gastrointestinal, Instituto Nacional de Cancerología, Mexico City, Mexico

* Corresponding author at: Avenida San Fernando 22, Belisario Domínguez Secc 16, 14080 Mexico City, Mexico. Tel. 5628 0400 Ext. 52105.

E-mail address: mersolis@hotmail.com

(K. Picazo-Ferrera).

2255-534X/ © 2020 Published by Masson Doyma México S.A. on behalf of Asociación Mexicana de Gastroenterología. This is an open access article under the CC BY-NC-ND license (<http://creativecommons.org/licenses/by-nc-nd/4.0/>).

Crohn's disease with esophagogastroduodenal involvement[☆]



Enfermedad de Crohn con compromiso esofagogastroduodenal

Inflammatory bowel disease is considered an immune-mediated entity that particularly involves the digestive tract, but extradigestive manifestations frequently occur. Crohn's disease usually presents with deep transmural involvement and can affect any part of the gastrointestinal tract, from the oral cavity to the anus. At diagnosis, the majority of patients with Crohn's disease present with a predominantly inflammatory pathology. Esophagogastroduodenal involvement is rare, with a low incidence estimated from 0.5 to 4% of the cases of Crohn's disease,¹ and so is considered a diagnostic challenge. Its diagnosis is based on the summation of clinical, endoscopic, histologic, and radiologic findings. A long list of differential diagnoses must first be ruled out, including lymphoma, adenocarcinoma, and tuberculosis.²

We present herein a previously healthy 24-year-old woman, coming from a rural area. She sought primary care attention due to 6 months of daily, colicky abdominal pain. It increased after meals, with moderate intensity, and was associated with frequent postprandial nausea and vomiting. Three months prior to her medical consultation, she experienced watery diarrhea, on average 4-6 times daily, with a consistency between 6 and 7 on the Bristol stool scale. The patient stated having had recurrent episodes of melena and a 17 kg weight loss. Upon physical examination, her health status was regular, and she was cachexic. She measured 154 cm in height, weighed 32 kg (her normal weight was 49 kg), and her BMI was 13.5 kg/m². She had moderate, colicky abdominal pain, with no peritoneal irritation.

The initial endoscopic studies described poor distension of the gastric walls, abundant fluids, and the retention of food remnants, as well as an infiltrating ulcerated lesion affecting almost the entire gastric body and antrum, with pyloric stricture. Probable gastric cancer was diagnosed. The endoscopic biopsies showed severe inflammatory changes due to the lymphoplasmacytic infiltrate and the presence of ulcerated material. Given the initial endoscopic suspicion of gastric cancer, staging was undertaken with abdominal computed axial tomography, which identified severe parietal thickening encompassing the entire gastric wall, predominantly affecting the corpus and antrum, and multiple adenopathies that were interpreted as neoplastic perigastric adenopathies. Because the first biopsies showed no malignancy, a new endoscopy was ordered, and it revealed the same endoscopic pattern. Due to the high suspicion of neoplasia, multiple biopsy samples were again taken, even utilizing the same-site biopsy technique. The results were similar to those of the first biopsies, and so a gastric endo-ultrasound study was ordered to evaluate the gastric walls, and a later transmural fine-needle aspiration of the gastric wall and the perigastric adenopathies was carried out. The lymph node and gastric FNA samples were insufficient and the pathology report was negative for malignancy.

The patient was evaluated by surgeons from the general surgery service, who recommended the diagnosis and staging of the supposed gastric cancer, with laparoscopic biopsies taken from the peritoneum and the perigastric lymph nodes. Those results were also negative. With that scenario, the patient was referred to our hospital to complete her diagnosis and provide palliative management.

Upon admission, the patient was identified in poor general condition, with marked cutaneous/mucosal pallor, and the sensation of a mass in the epigastrium. The admission laboratory test results showing altered acute phase reactants were striking: CRP 18.51 mg/dl (RV up to 1 mg/dl), erythrocyte sedimentation rate of 83 mm/h; hemogram with leukocytosis of 12,700 mm³, neutrophilia of 81.6% (absolute neutrophil count 10,400 mm³), hemoglobin of 7.8 g/dl, hematocrit of 23.7%, thrombocytosis of 747,000 mm³, severe hypoalbuminemia at 2.3 mg/dl, and nonreactive ELISA for HIV.

[☆] Please cite this article as: Betancur Salazar K, Mosquera-Klinger G. Enfermedad de Crohn con compromiso esofagogastroduodenal. *Revista de Gastroenterología de México.* 2020;85:481–484.